

IPS Implants®

Radius | Forearm Reconstruction

One Patient. One Solution

In the field of hand surgery we not only offer solutions for standard procedures, but also products for complex situations. Therefore, we regard ourselves as being a truly specialized partner in all aspects of hand surgery.

Table of Contents

	Pages
Introduction	4 - 5
Feature, Function and Benefit	6 - 9
Indications and Surgical Techniques	10 - 11
 Patient-specific Radius Reconstruction 	12 - 19
 Patient-specific Forearm Reconstruction 	20 - 29
Case Studies	30 - 33
Standard Implants, Instruments and Storage Systems to support	
IPS Implants [®] Radius and Forearm Reconstruction	34 - 41
The IPS® Product Range	42 - 43



IPS Implants[®] Radius | Forearm Reconstruction

In some cases, malunions can occur following distal radius and forearm fracture treatments. This can lead to reduced strength, pain and decreased mobility. Similar limitations can be also seen in congenital malposition cases.

In addition to standard fracture and reconstruction plates, KLS Martin offers patient-specific solutions for distal radius and forearm reconstructions. The portfolio ranges from the standard treatment to the combination with drill and marking guides up to the complete patient-specific treatment. Especially for complex cases the patient-specific radius or forearm reconstruction can be a solution.

IPS Implants[®] for the radius and forearm reconstruction are fixed with our proven standard and locking smartDrive[®] screws.

Limited instrumentation is required.

Feature, Function and Benefit

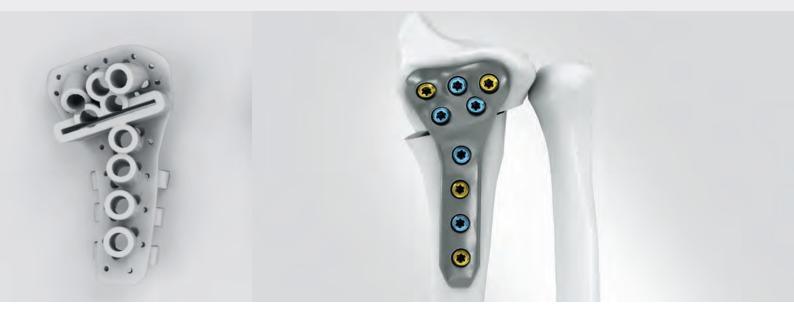

To create a new IPS[®] case, the CT scans of the affected and unaffected, contralateral patient's forearm will be uploaded to the IPS Gate[®]. IPS Gate[®] is a web-based platform and app which guides users through the whole process of requesting, designing and finalizing patient-specific solutions in a safe and efficient way. The integrated app chat function allows direct contact and direct communication between the people involved. With the "HTTPS" standard, IPS Gate[®] ensures encrypted data transmission, which is additionally certified by the TÜV Süd seal.

Based on the CT scans of the patient, the IPS® engineer prepares and plans the patient-specific reconstruction in coordination with the responsible surgeon. Afterwards, patient-specific implants, drill and marking guides and anatomical models are manufactured and shipped to the hospital for the procedure.

IPS Implants® Radius and Forearm Reconstruction - Planning Process

	Features Functions	Benefits
IPS Gate®	 Simple and efficient interaction with the IPS[®] engineers via IPS Gate[®] 	 Maximum mobility, flexibility and functionality
	 Planning, production, shipping and local support from a single source 	 Efficient and intuitive guidance through the whole process
Range of options for planning	 Anatomical reconstruction of the malunion is planned based on the healthy reference side 	 Best possible anatomical positioning and reconstruction
	 Virtual predetermination of the osteotomy line and screw positions for the patient- specific guide 	 Precise and predictable transformation of the planning into the treatment
	 Planning and design of a patient-specific implant with individual features (e.g. shape, design and plate profile) 	 Anatomical fitting of the IPS Implant[®] is guaranteed Axial and rotational deformities are reconstructed and considered
	 Planning with a patient-specific guide in combination with a standard plate is a possibility for cases that do not require a patient-specific additive manufactured plate 	 Efficient and safe combination of a standard radius reconstruction plate with virtual planning leading to a drill and marking guide for simple reconstruction
Treatment	 Planning and processing time for the patient-specific solution (e.g. guide and implant) within 10 - 12 business days 	 Time saving with efficient case processing



Feature, Function and Benefit



Patient-specific implants, drill and marking guides and anatomical models are made from various materials using state-of-the-art fabrication technologies.

Anatomic models are great visual aids and also confirm that the surgical guide and plate fit as planned. The implants and guides transfer the previously created digital 3D plan into surgery. The guides are fixed on the bone with Kirschner wires. Predictive screw holes are built into the surgical guide. After the holes are pre-drilled, the osteotomies may be marked and performed following removal of the guide. Finally, the patient-specific implant brings the bone segments into the planned anatomical position and is fixed with Ø 2.5 mm or 3.0 mm smartDrive® standard and/or locking screws.

Thanks to computer-based preoperative planning, functionalized patient-specific drill- and marking guides and implants can be implemented in the surgery with unprecedented precision.

IPS Implants® Radius and Forearm Reconstruction - Models, Guides, Implants

Image: Size Reduced Size anatomical shape and dimensions of the open wedge osteotomy is provided Image: Size Reduced Size Support in positioning of distal boost segments for intra-articular and complex lengthening radius reconstructions			Features Functions	Benefits
Image: Size Reduced Size Image: Size			postoperative situation is produced and allows a "fit check" of the guide and the	
additive manufacturing provides complete freedom of design for guides Image: Second	Enlarged Size	Reduced Size	anatomical shape and dimensions of the	complex lengthening radius
 Fixation with Kirschner wires Precise reconstruction result Holes for pre-drilling in the planned angulation Several marking slots can be combined in one guide Specifically for the forearm reconstruction Y-shaped arm with Kirschner wire fixation Precise positioning of the guide 	Drill and marking	guide		 Additive manufacturing technology provides complete freedom of
 Holes for pre-drilling in the planned angulation Several marking slots can be combined in one guide Specifically for the forearm reconstruction Y-shaped arm with Kirschner wire fixation Precise positioning of the guide 			Eivation with Kircohner wires	
in one guide Specifically for the forearm reconstruction Y-shaped arm with Kirschner wire fixation Precise positioning of the guide			 Holes for pre-drilling in the planned angulation 	
 Y-shaped arm with Kirschner wire fixation Precise positioning of the guide 			-	
and funtionalized implants				complete flexibility in implant design and funtionalized implantsNo sharp edges because cutting or
 Manufactured as standard from High implant stability TI6AI4V titanium alloy 	000			 High implant stability
 Possibility to fix the plate multi-vectorial With Ø 2.5 mm and /or Ø 3.0 mm standard or locking screws 			with Ø 2.5 mm and /or Ø 3.0 mm standard	 Highest individuality and stability

Step to Step to Optimal Treatment

Indications

IPS Implants® Radius Reconstruction

Correction osteotomies of the distal radius

IPS Implants® Forearm Reconstruction

Correction osteotomies of the radius and/or ulna

Typical Examples

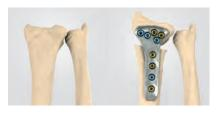

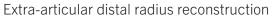

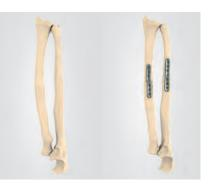

Forearm reconstruction including the radius and the ulna

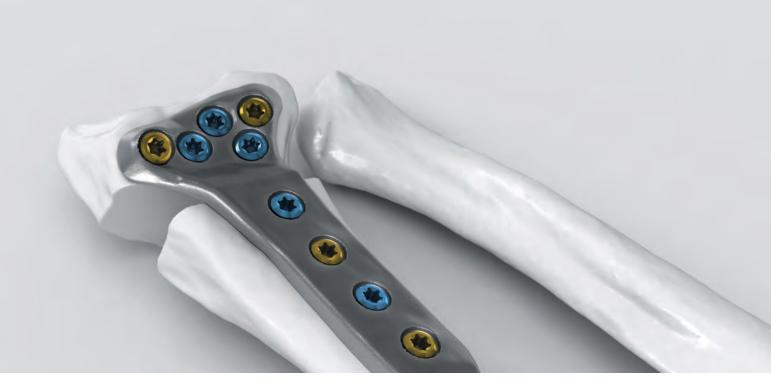

Surgical Techniques

Patient-specific Radius Reconstruction with IPS Implants® Radius Reconstruction Dr. med. Stephan Schindele	Pages 12-19	
Patient-specific Forearm Reconstruction with IPS Implants® Forearm Reconstruction Dr. med. Jan-Ragnar Haugstvedt	Pages 20-29	

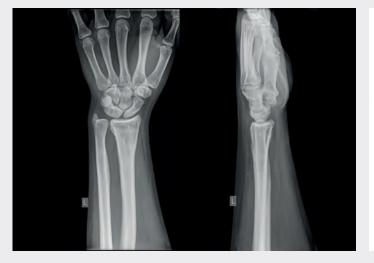

Preoperative presentation

This 17-year old patient was involved in a motor vehicle accident when he was 14 years old and suffered an extra-articular radius fracture of the non-dominant left side with dorsal dislocation. Primary treatment comprised of closed reduction, K-wire fixation and immobilization in a cast. Follow-up radiographs demonstrated increasing dorsal angulation which could not be adequately controlled by corresponding cast changes. The patient presented two years following the traumatic injury and his surgical options were discussed at this time. The patient noted weight bearing complaints and limitation in pronation/supination. Radiology reports showed a marked dorsal angulation of the distal radius with significant shortening. Less than a year later, the patient presented again at the hand surgery clinic with persistent pain during wrist movement, particularly in palmar flexion and when changing between pronation and supination. The definite radiological malalignment of the distal radius indicated the need for corrective osteotomy with 3D reconstruction and customized plating.

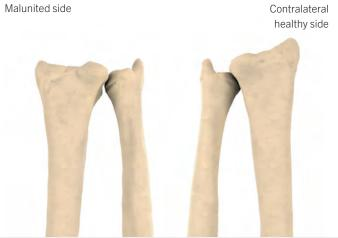

Virtual planning

To create the case, the patient data of both forearms and other case-related information are uploaded to the web-based IPS Gate® platform.

The IPS® engineer generates the case planning based on the information and requirements of the user. An integrated chat function and web meetings are available for direct communication between the IPS® engineer and the user.

Note that the upper and all subsequent illustrations display the palmar view. The left distal radius is affected.

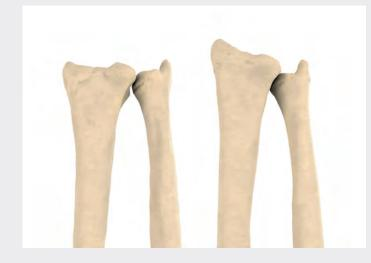

Virtual planning: mirroring and osteotomy gap

The healthy anatomical region is mirrored and compared with the affected region. The postoperative position and the osteotomy line are defined by the clinical parameters and requirements. The bone segments are positioned by referencing the healthy contralateral radius.

The resulting osteotomy gap is measured.

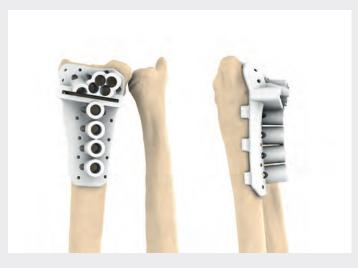

Virtual planning: guide and implant

In consultation between the IPS[®] engineer and the surgeon the optimized postoperative anatomical position is defined as well as the number and location of screw holes in the guide and the implant.

In the final step the user approves the implant design for production.

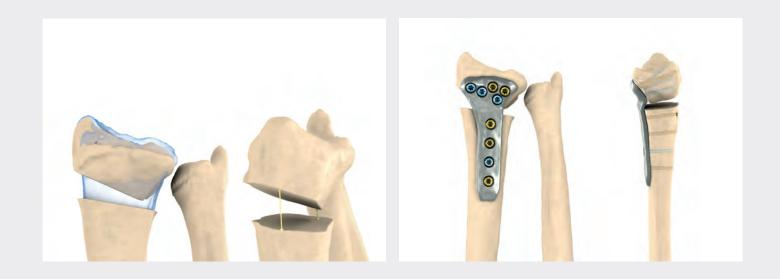

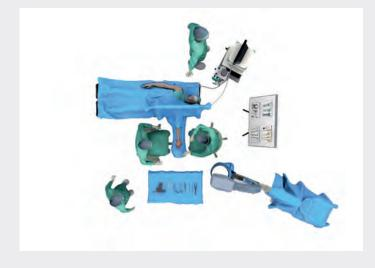

Patient positioning

Position the patient supine on the operating table. A tourniquet is applied to the upper arm and the hand is positioned on the operating table.

In addition to the general surgical instruments, this procedure requires intraoperative monitoring by fluoroscopy. The imaging machine used in the procedure should be prepared with sterile drapes and positioned accordingly in the operating room. This maintains the exact setting once selected and reduces the radiation dose for both the patient and surgeon. For certain indications the use of a horizontal hand distraction frame may be helpful.

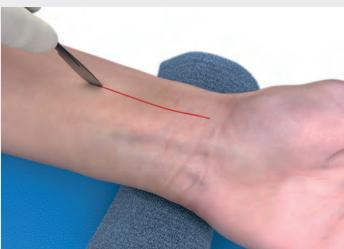

Radiopalmar approach

Incise the skin over the distal radius in a straight line about 7 cm long. Depending on the malalignment, the incision may be extended distally and radially at an angle across the wrist crease. The longitudinal axis should run between the tendon of the flexor carpi radialis (FCR) muscle and the radial artery. If necessary, the skin incision may also be extended proximally in a straight line.



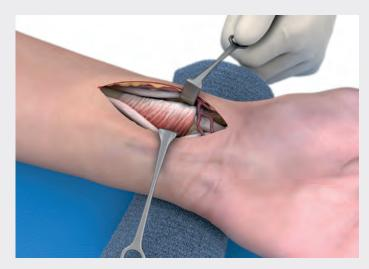

Dissection

After subcutaneous dissection and hemostasis, dissect down into the space between the FCR tendon and the radial artery. Spare any small skin nerves and especially the palmar branch of the median nerve. Retract the soft tissue radially and ulnar with blunt retractors. Free the flexor pollicis longus (FPL) tendon and muscle and retract it ulnar as well. Follow this with exposing the broad pronator quadratus muscle, which covers the distal radius.

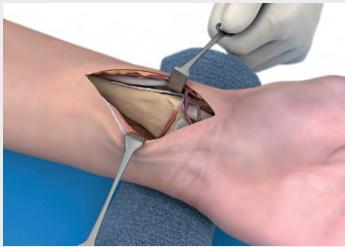

Exposing the radius

Sharply dissect the pronator quadratus muscle together with its fascia radially off the distal radius in L-shaped fashion, continue the dissection ulnar and then retract the soft tissue. By now, the distal radius should be fully exposed on the palmar aspect and detached from the muscle. Continue the radial dissection to the dorsal aspect of the radius. To this end, the brachioradial tendon must be partially or completely detached from the radius and, in addition, for safe positioning of the guide it is recommended to open the first extensor tendon compartment and expose the tendons therein (APL and EPB). Carry the dissection close to the bone posterior to the fourth extensor tendon compartment. Leave the superficial branches of the radial nerve within the subcutaneous tissue. Also bluntly detach the second, third and fourth extensor tendon compartment from the radius. After opening the third extensor tendon compartment release the extensor pollicis longus (EPL) tendon. If possible, leave the radial artery and its accompanying veins protected in the subcutaneous tissue. Only dissect the radial artery and retract it ulnar in case of extensive and complex corrections as well as preexistent scarring on the extensor aspect following previous surgery. This provides a better overview of the distal radius on the extensor aspect. Retract the flexor carpi radialis, flexor pollicis longus and possibly other muscles together with the pronator quadratus with Langenbeck retractors. On the radial aspect, protect the radial artery together with the subcutaneous tissue and the extensor tendons with a Hohmann retractor.

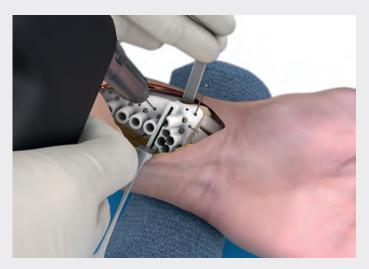

Positioning and using the drill and marking guide

Position the guide as defined in the preoperative planning and as illustrated in the case report (customized planning documentation). It is recommended to check the guide position on the supplied bone model, e.g., that it precisely matches the distal radius and is fixed in place. Exact positioning of the guide on the bone is aided by the structural integration of anatomical landmarks. Temporarily fix the guide in place with at least three or four K-wires through the preferred holes.

Confirm the correct position of the guide by subsequent fluoroscopy. Only continue with the following steps of the procedure if the guide position is correct.

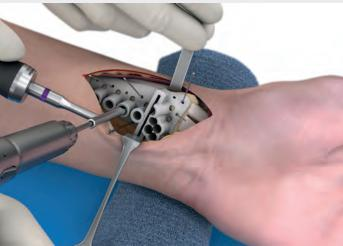

Pre-drilling

In the next step, with the help of the IPS Implants[®] drill and marking guide and the corresponding smartDrive[®] drill guide drill the core holes for the subsequent screw implantation. It is essential that the correct drill guide corresponding to the screw diameter is inserted into the predictive screw holes. Bicortical drilling and screw placement is mandatory in the proximal shaft. However, when placing distal screws monocortical drilling and fixation may suffice. Depending on the situation, 2.5 mm or 3.0 mm diameter screws may be used. In general, smartDrive[®] screws with a diameter of 2.5 mm are used.

smartDrive [®] screw	Core hole	Drill guide	Color coding
Ø 2.5 mm	Ø 2.0 mm	26-166-25-07	Purple
Ø 3.0 mm	Ø 2.5 mm	26-166-27-07	Orange

 Drill guide monoaxial Ø 2.0 mm drill
 Drill guide Ø 2.5 mm drill
 Core hole drill AO attachment Ø 2.5 mm

Recos® K-wire Ø 1.2 mm, 120 mm

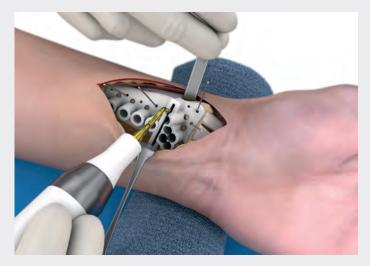

Marking the osteotomy line

Mark the osteotomy line in the guide with a piezoelectric saw. Once completed, remove the K-wires and the guide.

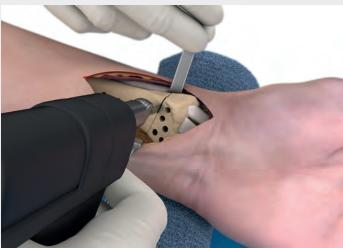

Completing the osteotomy

After another visual check of the marked osteotomy line, complete the planned osteotomy. A saw blade with the following dimensions may be used:

- Cutting width (thickness): 0.38 0.8 mm
- Width: 9 15 mm
- Length: 31 40 mm

A 0.38 mm thick saw blade is recommended. The thinner the saw blade, the more precise the osteotomy will be with the least amount of bone loss.

With completing the osteotomy line retract the soft tissues ulnar, and on the radial aspect protect the radial artery together with the dorsal extensor tendons with a Hohmann retractor. Do not injure the extensor tendons with the saw blade, particularly on the extensor aspect. The tendons must be protected accordingly with a retractor from the radial aspect. After completion of the osteotomy, free the distal fragment from the proximal radius with a small arthrodesis retractor, thereby freeing the soft tissues on the extensor aspect. Insert the arthrodesis retractor on the dorsal aspect of the cortex.

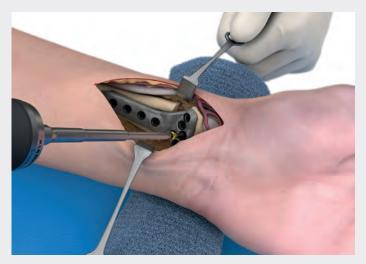

Distal implant fixation

Position the customized implant on the distal fragment and then insert screws in all plate holes in the distal section of the plate. For complete fixation of the plate to the bone, one or two holes should be secured with standard cortical screws. Locking screws may be used to complete fixation in any remaining open screw holes. To ensure correct placement of the screws in the holes, place all screws in their appropriate hole before tightening. First, tighten the cortical screw(s) which will force the plate onto the fragment. Determine the length of each screw with the depth gauge. Alternatively, these measurements may be taken from the case report.

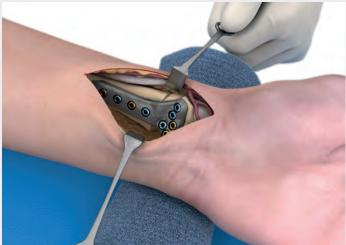

Proximal implant fixation

After correct plate fixation on the distal fragment, reduce the plate to the proximal radius. In large corrections with long extension of the distal fragment the use of reduction forceps is recommended. Now secure the predrilled holes on the radius shaft with the corresponding smartDrive® screws. Again, it is recommended to primarily secure two screw holes with standard smartDrive® screws to ensure correct placement of the plate on the shaft of the radius. Depending on the level of correction, some cases may require bone grafting between the proximal and distal fragments, autologous bone is recommended. Gaps of a few millimeters may usually be filled with autologous cancellous bone.

Optional: A bicortical bone chip from the iliac crest may be harvested with the iliac crest bone mill (23-190-05-07). Before insertion into the gap, the harvested bone chip can be modelled exactly according to the model supplied.



Depth gauge single-hand principle



Srewdriver





Depth gauge single-hand principle

Srewdriver

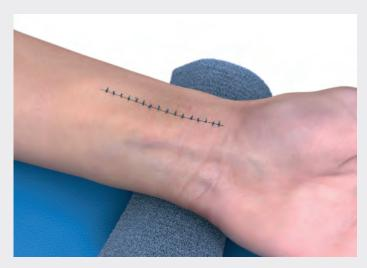

Wound closure

As far as possible, reposition the pronator quadratus muscle over the plate to minimize any contact with the flexor tendons and muscles. After lavage and check for hemostasis place a suction drain and close the wound with subcutaneous sutures and atraumatic skin sutures.

Then document the postoperative result with a final radiograph. And finally, apply a sterile dressing and a forearm plaster cast.

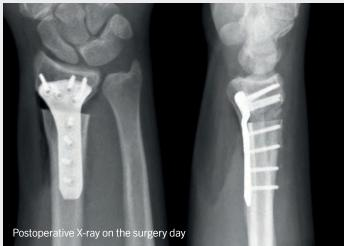

Postoperative care

During the initial postoperative phase, the patient should consistently elevate the affected arm and be instructed to perform appropriate finger exercises. Postoperative pain management should be considered.

With the first postoperative dressing change after 2 - 5 days, replace the forearm cast with a stable wrist splint. In addition, initiate non-weight bearing mobilization exercises for the wrist in all planes with the cuff in place.

After 6 - 8 weeks schedule the first clinical and radiological follow-up (affected wrist in two planes) with assessment of the consolidation. The splint should be worn until then. Tolerance to weight bearing activities should be assessed based on the level of osseous union.

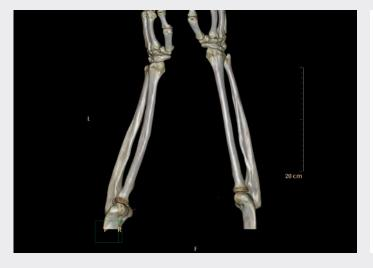

Preoperative presentation

The patient is an 18-year old young man, who had a fracture of his left forearm when he was 14 years old. The fracture was conservatively treated. He ended up with malalignment on both his radius and ulna resulting in pain and reduced rotation of the forearm, especially in pronation. He aspires to be an electrician, however experiences problems when working. Due to the malalignment and after discussion with the patient, it was decided to perform correctional osteotomies of the forearm bones using patient-specific planning, guides and implants.

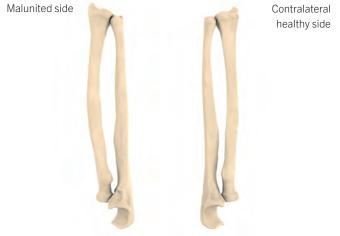

Virtual planning

To create a case, the patient data of both forearms and caserelated information are uploaded to the web-based platform IPS Gate[®]. The data is prepared by the IPS[®] engineer for case planning on the basis of the user's requirements and information. An integrated chat function and web meetings are available for direct communication between the IPS[®] engineer and user.

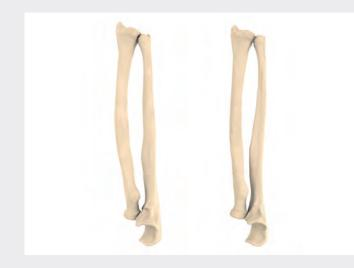

Virtual planning: mirroring and osteotomy line

The healthy anatomical side is mirrored and compared with the affected region. With the clinical specification and requirements, the postoperative position and the osteotomy lines are defined.

The bony segments are positioned on the basis of the healthy forearm.

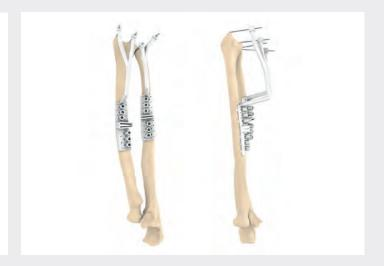

Virtual planning: guides and implants

First, the number and position of the screw holes are determined. The surgical guides with marking slots for osteotomies and predictive screw holes are then designed in conjunction with the patient-specific implants.

The drill and marking guides include a distal arm with a Y-shaped end allowing Kirschner wires to aid in guide positioning.

Obtaining surgeon approval is the final step prior to production.

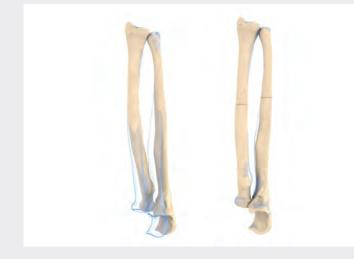

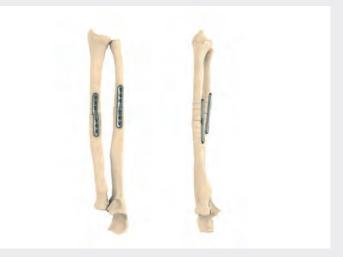



Patient positioning

The patient is placed in supine position. The hand that requires surgery is placed on the extension table with a sterile drape up to the elbow, allowing flexion-extension of the elbow as well as full rotation of the forearm. A tourniquet is used, and a fluoroscope is available at all times during surgery.

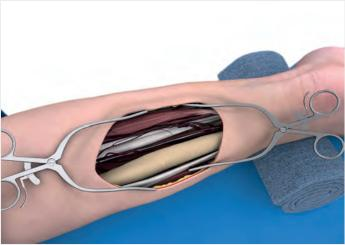

Ulnar approach and exposing the ulna

A skin incision with a length of approx. 9 - 11 cm is made along the distal ulna between the ECU and the FCU. The incision is made according to the previously planned implant position which is shown in the case report.

After the skin is incised, the soft tissue is opened while taking care to protect the small branches of the nerves. The fascia is incised in line with the skin incision between the flexor and the extensor carpi ulnaris muscles down to the ulna. The ulnar nerve and the ulna artery should be retracted at all times. The periosteum over the ulna is incised and released so the volar side of the ulna is exposed for guide positioning and plate fixation.



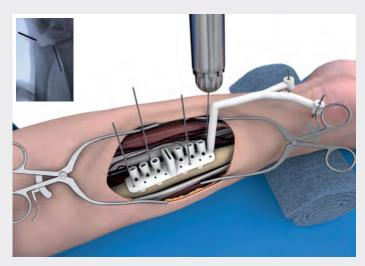

Positioning of the drill and marking guide on the ulna

The drill and marking guide is aligned with the ulna as defined in the preoperative planning and illustrated in the case report. It is recommended to check the guide position on the bone model to aid in correct anatomic placement and fixation of the guide. The exact guide positioning is supported by anatomical landmarks integrated in the guide.

Kirschner wires are inserted into the two guidance holes of the distal arm of the guide and slid down until they reach the skin. Visually and through palpation the correct guide position is checked according to the defined bony reference points where the Kirschner wires point to. The guide is then fixed to the ulna using Kirschner wires.

Fluoroscopy is used to confirm the correct position of the guide and to make corrections if necessary. Correct guide positioning should be confirmed prior to moving onto the next surgical step. Note: Alternatively, it is possible to position the distal Kirschner wires percutaneously until they reach the bony reference points while ensuring no nerves, main blood vessels, muscles or tendons are affected.

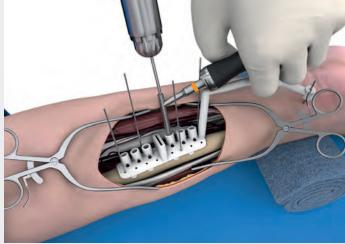

Pre-drilling of the ulna

In the next step, the core holes are pre-drilled bicortically with the drill and marking guide and using the appropriate drill guide from the Recos[®] standard instruments. Usually, Ø 3.0 mm smartDrive[®] screws are used.

smartDrive [®] screw	Core hole	Drill guide	Color coding
Ø 2.5 mm	Ø 2.0 mm	26-166-25-07	Purple
Ø 3.0 mm	Ø 2.5 mm	26-166-27-07	Orange

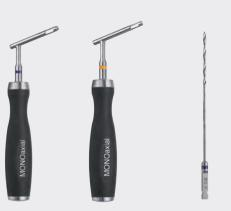



Recos® K-wire Ø 1.2 mm, 120 mm Drill guide Drill guide monoaxial monoaxial Ø 2.0 mm drill Ø 2.5 mm

Drill guideCore hole drillmonoaxialAO attachmentØ 2.5 mm drillØ 2.0 mm

Core hole drill AO attachment Ø 2.5 mm

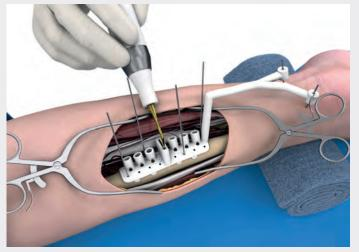

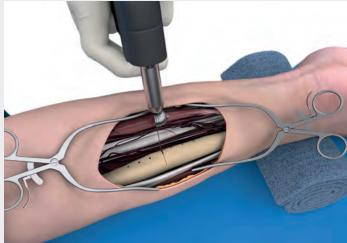

Marking of the osteotomy line on the ulna

Now, the osteotomy line is marked on the bone using a piezoelectric saw.

The Kirschner wires and the drill and marking guide are removed.

Completing the osteotomy on the ulna

After visual control, the ulna osteotomy is performed. The thinner the sawblade the more precise the osteotomy can be performed and the less bone will be lost. A saw blade with the thickness of 0.38 mm is recommended and the following blade dimensions can be used:

- Cutting width (thickness): 0.38 0.8 mm
- Width of working blade: 9 15 mm
- Length: 31 40 mm

The soft tissue should be retracted and secured from the saw blade on both sides.

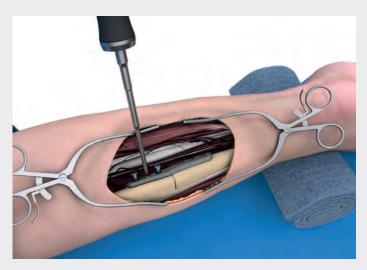

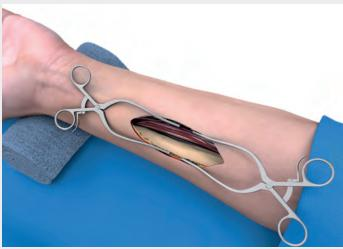

Proximal implant fixation on the ulna

First, the ulnar implant is placed in its correct anatomic orientation. It is recommended to insert standard smartDrive® screws into one or two core holes on the proximal side of the implant. For the other core holes locking smartDrive® screws can be used. For the correct plate positioning all screws should be inserted before the final screw tightening of the proximal implant area. The screw lengths are defined with the depth gauge. Alternatively, measurements will also be defined in the case report.

The ulnar implant will be fixed distally before the radius implant has been fixed proximally.

Henry approach and exposing the radius

With the arm in a supinated position, the Henry approach is used. The incision is made according to the previously planned implant position which is shown in the case report.

After the skin incision, the smaller nerves are protected and the fascia between the musculus brachioradialis and musculus flexor carpi radialis is dissected. The radial artery is identified and protected. Branches of the artery are ligated which allows moving the artery in order to approach the shaft of the radius. Nerves should be identified and protected. Muscles attached to the radius (musculus flexor pollicis longus and musculus pronator teres) are released.

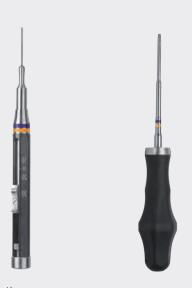

Depth gauge single-hand principle

Srewdriver

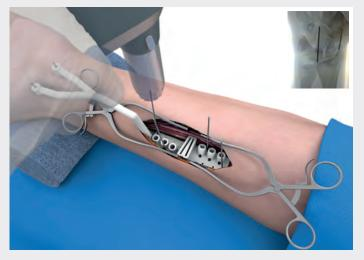

Positioning of the drill and marking guide on the radius

The drill and marking guide is aligned with the radius as defined in the preoperative planning and illustrated in the case report. It is recommended to check the guide position on the delivered bone model so that the guide can be positioned and fixed precisely. The exact guide positioning is supported by integrated anatomical landmarks in the guide.

Kirschner wires are inserted into the two guidance holes of the distal arm of the guide and slid down until they reach the skin. Visually and through palpation the correct guide position is checked according to the defined bony reference points where the Kirschner wires point to. Then the guide is provisionally fixed on the ulna using Kirschner wires. Fluoroscopy is used to confirm the correct position of the drill and marking guide and to make correction if necessary. Only when the correct guide position is achieved, the next steps should be performed.

Note: Alternatively, it is possible to position the wires percutaneously until they touch the bony reference point but no nerves, main blood vessels, muscles or tendons should be affected.

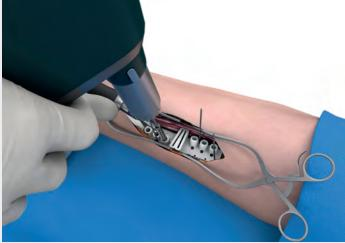

Pre-drilling of the radius

In the next step, the holes are pre-drilled bicortically with the drill and marking guide using the appropriate drill guide from the Recos[®] standard instruments. Usually, smartDrive[®] screws with a diameter of 3.0 mm are used.

smartDrive [®] screw	Core hole	Drill guide	Color coding
Ø 2.5 mm	Ø 2.0 mm	26-166-25-07	Purple
Ø 3.0 mm	Ø 2.5 mm	26-166-27-07	Orange

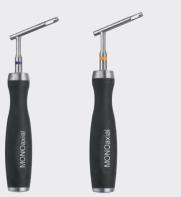

Drill guide

monoaxial

Ø 2.0 mm drill Ø 2.5 mm drill

Drill guide

monoaxial



AO attachment AO attachment

Core hole drill

Ø 2.5 mm

Core hole drill

Ø 2.0 mm

Recos® K-wire Ø 1.2 mm, 120 mm

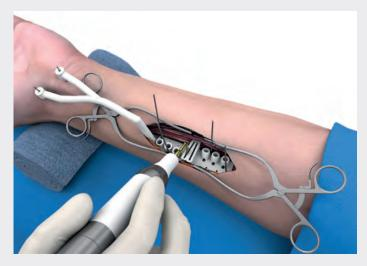

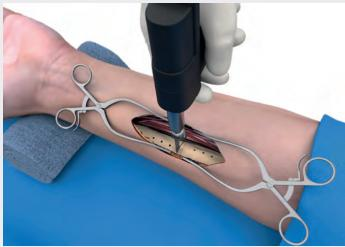

Marking the osteotomy line on the radius

Now, the osteotomy line is marked on the bone using a piezoelectric saw.

The Kirschner wires and the drill and marking guide are removed.

Completing the osteotomy on the radius

After visual control, the radius osteotomy is performed. The thinner the sawblade the more precise the osteotomy can be performed and the less bone will be lost. A saw blade with the thickness of 0.38 mm is recommended and the following blade dimensions can be used:

- Cutting width (thickness): 0.38 0.8 mm
- Width of working blade: 9 15 mm
- Length: 31 40 mm

The soft tissue should be retracted and secured from the saw blade on both sides.

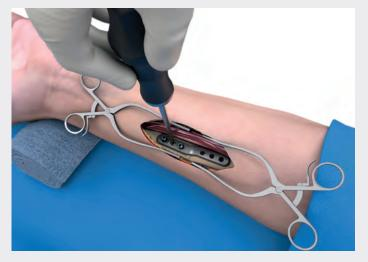

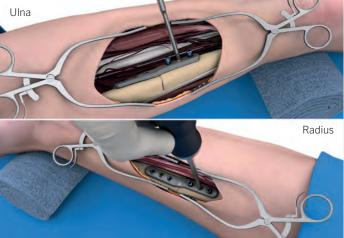

Distal implant fixation on the radius

First, the radius implant is positioned in its correct anatomic orientation. It is recommended to insert standard smartDrive® screws into one or two plate holes in the distal implant area. For the other plate holes locking smartDrive® screws can be used. For the correct plate positioning all screws should be inserted before the final screw tightening of the distal implant area. The screw lengths are defined with the depth gauge.

Alternatively, the lengths can also be taken from the case report.

Final implant fixations on the ulna and the radius

Autologous cancellous bone can be used for filling small gaps. The iliac crest or residual fragments from the distal radius can be used when bone grafting for larger gaps is required. For this purpose, the iliac crest bone mill (23-190-05-07) can be used.

Since the ulna is the stable bone of the forearm, the fixation of the ulna is completed first. Therefore, the distal part of the ulna is fixed now (upper picture). It is recommended to insert standard smartDrive® screws into one or two plate holes on the distal aspect of the plate. Locking smartDrive® screws may be used in the remaining holes. For the correct plate positioning all screws should be inserted before the final fixation of the distal implant area. The screw lengths are defined with the depth gauge. Alternatively, the lengths can also be taken from the case report.

Following the fixation of the ulna (and application of the bone graft) the proximal aspect of the radius plate may now be fixed (lower picture) just like described above for the ulna.





Depth gauge single-hand principle

Srewdriver



Depth gauge single-hand principle Srewdriver

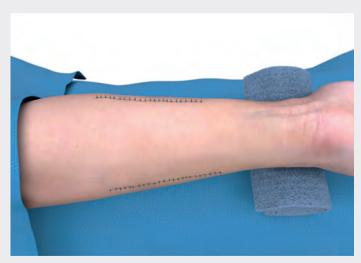

Wound closure

The muscles are reattached wherever possible. The tourniquet is released, hemostasis is performed, and if necessary, a Redon suction drain is used. The wounds are closed in layers. The closed wounds are covered with sterile dressings and the arm is immobilized in a forearm cast. Once the correction has been completed the result in the OR is documented by imaging.

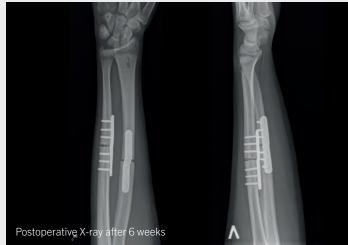

Postoperative care

In the first postoperative phase, the operated arm is elevated and appropriate pain treatment is given. The hand/arm should be observed for any change of temperature, color and/or sensation. If so, the cast should be opened or removed.

If radiographs are taken in the operating room and are stored for documentation, no radiographs are necessary postoperatively. The cast should be left on for 14 days and removed when the patient returns for removal of sutures and inspection of the wound. At this time radiographs are recommended. When a double osteotomy is performed, a cast should be left on for 4 - 6 weeks, however no upper arm cast should be necessary. The patient comes back for cast removal when radiographs are taken for evaluation of healing of the osteotomies. Usually the osteotomies are clearly visible for a longer time, however wrist motion and forearm rotation should be started under supervision of a hand therapist. The patient should come back for follow-up when the function returns, there is no pain and the osteotomies are healed.

Case Studies Patient-specific Radius Reconstruction

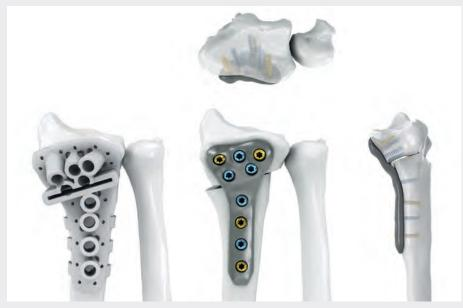

Treatment of a distal radius malunion, tilted to dorsal, with an extra-articular radius reconstruction and shift of the distal segment to volar and ulnar.

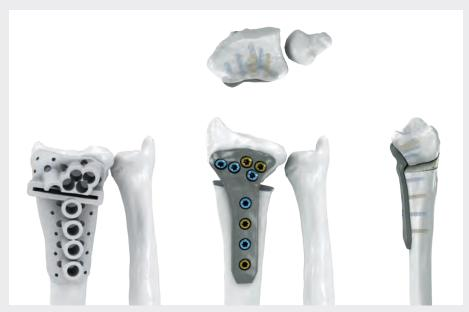

Treatment of a distal radius malunion tilted to dorsal with an extra-articular radius reconstruction including an opening wedge osteotomy.

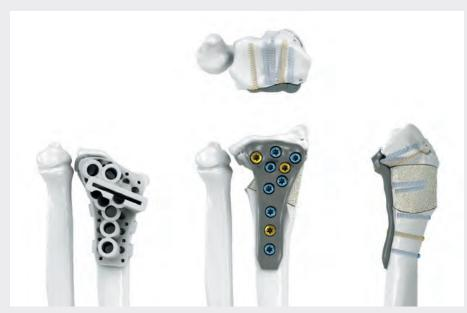

Treatment of a distal radius malunion with an extra-articular radius reconstruction. The distal segment was lengthened and rotated ulnar. An 8 to 18 mm large iliac crest bone graft was harvested and inserted into the gap.

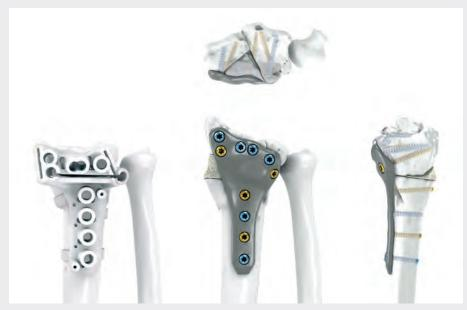

Treatment of a distal radius malunion with an intra-articular radius reconstruction with three distal segments rotated to ulnar. All three marking osteotomies were incorporated into one single guide.

Case Studies Patient-specific Forearm Reconstruction

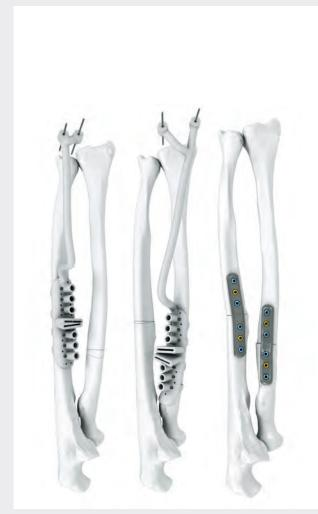

Treatment of a radius and ulna malunion with a forearm reconstruction. Resections and rotational changes were required on both bones.

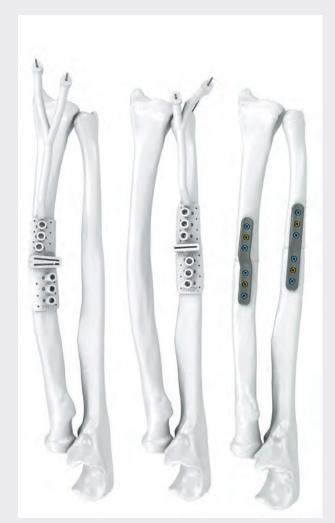

Treatment of a radius and ulna malunion with a forearm reconstruction. The radius required the resection of a 1.8 mm-wedge of bone.

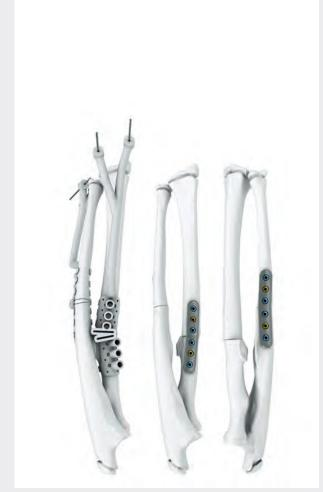

Treatment of a radius-ulna-synostosis with a forearm reconstruction including resections and rotational changes of both bones.

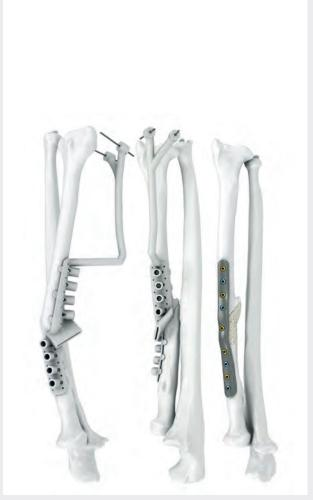

Treatment of a radius with a forearm reconstruction including a gap of 36 mm. The defect was grafted with a wedge shaped bone segment and fixed to the plate using one smartDrive® screw.

Optional Standard Implants for Patient-specific Radius Reconstruction – Plates

Recos® radius reconstruction 3/2-hole Length 70 mm Width 21 mm



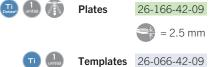





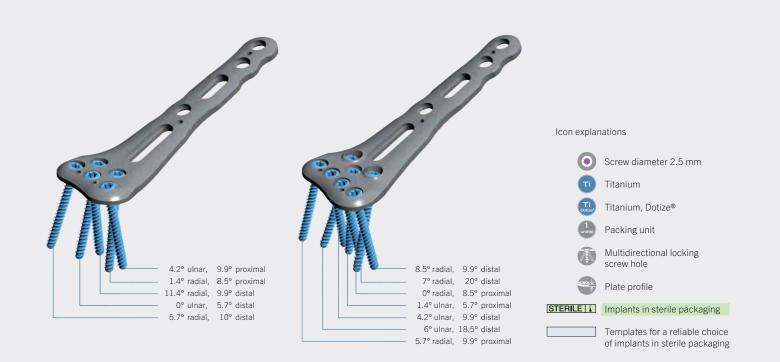

Recos[®] radius reconstruction 4/3-hole

Length 70 mm Width 24 mm

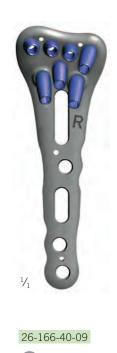





Plates

ті

Templates 26-066-40-09

Standard Implants for Patient-specific Radius Reconstruction – Screws

Screws Multidirectio locking screv Ø 2.5 mm O TI C Itor		
Length	Item No.	STERILE R
8 mm	26-905-08-09	26-905-08-71
9 mm	26-905-09-09	26-905-09-71
10 mm	26-905-10-09	26-905-10-71
11 mm	26-905-11-09	26-905-11-71
12 mm	26-905-12-09	26-905-12-71
13 mm	26-905-13-09	26-905-13-71
14 mm	26-905-14-09	26-905-14-71
15 mm	26-905-15-09	26-905-15-71
16 mm	26-905-16-09	26-905-16-71
17 mm	26-905-17-09	26-905-17-71
18 mm	26-905-18-09	26-905-18-71
19 mm	26-905-19-09	26-905-19-71
20 mm	26-905-20-09	26-905-20-71
22 mm	26-905-22-09	26-905-22-71
24 mm	26-905-24-09	26-905-24-71
26 mm	26-905-26-09	26-905-26-71
28 mm	26-905-28-09	26-905-28-71
30 mm	26-905-30-09	26-905-30-71

Screws Standard cortical screw Ø 2.5 mm	¹ / ₁	
Length	Item No.	STERILE R
8 mm	26-906-08-09	26-906-08-71
9 mm	26-906-09-09	26-906-09-71
10 mm	26-906-10-09	26-906-10-71
11 mm	26-906-11-09	26-906-11-71
12 mm	26-906-12-09	26-906-12-71
13 mm	26-906-13-09	26-906-13-71
14 mm	26-906-14-09	26-906-14-71
15 mm	26-906-15-09	26-906-15-71
16 mm	26-906-16-09	26-906-16-71
17 mm	26-906-17-09	26-906-17-71
18 mm	26-906-18-09	26-906-18-71
19 mm	26-906-19-09	26-906-19-71
20 mm	26-906-20-09	26-906-20-71
22 mm	26-906-22-09	26-906-22-71
24 mm	26-906-24-09	26-906-24-71
26 mm	26-906-26-09	26-906-26-71
28 mm	26-906-28-09	26-906-28-71
30 mm	26-906-30-09	26-906-30-71



Screws Multidirection locking screw Ø 3.0 mm	
Length	Item No.
8 mm	26-908-08-09
9 mm	26-908-09-09
10 mm	26-908-10-09
11 mm	26-908-11-09
12 mm	26-908-12-09
13 mm	26-908-13-09
14 mm	26-908-14-09
15 mm	26-908-15-09
16 mm	26-908-16-09
17 mm	26-908-17-09
18 mm	26-908-18-09
19 mm	26-908-19-09
20 mm	26-908-20-09
22 mm	26-908-22-09
24 mm	26-908-24-09
26 mm	26-908-26-09
28 mm	26-908-28-09
30 mm	26-908-30-09

Screws Standard cortical screw Ø 3.0 mm	Ψ1
Length	Item No.
8 mm	26-909-08-09
9 mm	26-909-09-09
10 mm	26-909-10-09
11 mm	26-909-11-09
12 mm	26-909-12-09
13 mm	26-909-13-09
14 mm	26-909-14-09
15 mm	26-909-15-09
16 mm	26-909-16-09
17 mm	26-909-17-09
18 mm	26-909-18-09
19 mm	26-909-19-09
20 mm	26-909-20-09
22 mm	26-909-22-09
24 mm	26-909-24-09
26 mm	26-909-26-09
28 mm	26-909-28-09
30 mm	26-909-30-09

Instruments for Patient-specific Radius and Ulna Reconstruction



1/2

26-166-13-07 K-wire dispenser Ø 1.2 mm 17.5 cm / 6 ¾"





St 10

22-627-12-05 K-wires Ø 1.2 mm 12 cm / 4 ¾"



26-166-27-07 Drill guide monoaxial 13.5 cm / 5 ¼"





26-166-32-07 Drill guide monoaxial 13.5 cm / 5 ¼"





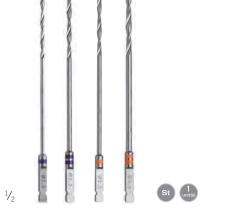





Screw	Ø	Non-sterile	STERILE
smartDrive®	2.5 mm 🧿		
Core hole	2.0 mm	26-950-20-07	26-950-21-07
Gliding hole	2.5 mm	26-950-25-07	26-950-26-07
smartDrive®	3.0 mm 🧿		
Core hole	2.5 mm	26-950-30-07	26-950-30-71
Gliding hole	3.0 mm	26-950-31-07	26-950-31-71

Instruments and Storage Systems for Patient-specific Radius and Ulna Reconstruction



Attachment	STERILE
AO	26-166-15-71
Stryker	26-166-16-71
madriMed	26-166-17-71





26-166-21-07 Depth gauge single-hand principle 15 cm / 5 ¾"





26-166-18-07 Screwdriver T8

18 cm / 7"





26-166-19-07 Screwdriver T8 rotary 19 cm / 7 ½"





Storage system	
55-910-10-04	Storage set consisting of:
	lid, instrument insert, storage cage, circular screw rack Ø 2.5 mm, single-sided
55-910-11-04	Storage set consisting of:
	lid, instrument insert, storage cage, circular screw rack Ø 2.5/3.0 mm, double-sided



55-910-59-04 Lid

1 unit(s)



55-910-13-04 Instrument insert for storage system



55-910-14-04 Storage cage



55-910-39-04 smartDrive® Ø 2.5 mm circular screw rack, single-sided



55-910-12-04 smartDrive® Ø 2.5/3.0 mm circular screw rack, double-sided



1 unit(s)

The IPS® Product Range





IPS Implants® Radius and Forearm Reconstruction

The IPS Implants[®] Radius and Forearm Reconstruction solution enables the user to address complex surgical procedures through a user-friendly individualized approach. CT-based planning and a 3D-printed implant allow the user to achieve the planned post-op result with a very stable construct.

Besides the standard treatment of radius malunion, KLS Martin offers patient-specific solutions for the distal radius as well as forearm reconstruction procedures. Creating surgical plans and guides to our standard plates is an option. Additionally, patientspecific implants achieved through additive manufacturing are also available for complex procedures.

IPS Implants[®] for radius and forearm reconstruction are fixed with a combination of our smartDrive[®] standard and locking screws. Instrumentation is limited to the essentials.



IPS Gate®

The web-based platform and app guide surgeons and users reliably and efficiently through the process of inquiring about, planning and completing patient-specific products. With the HTTPS standard IPS Gate[®] guarantees encrypted data transmission, which is additionally certified by the TÜV Süd seal.





IPS Implants®

Patient-specific implants, planning aids and anatomical models are made from various materials using state-of-the-art fabrication technologies. Thanks to computer-based planning and functionalized patientspecific implants, preoperative planning can be implemented in surgery with unprecedented precision.

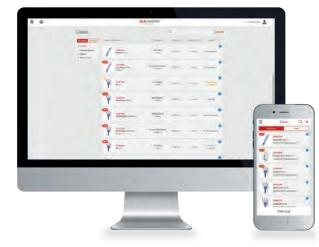

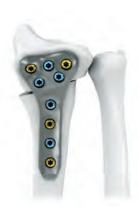

KLS Martin Group

KLS Martin Australia Pty Ltd. Sydney - Australia Tel. +61 2 9439 5316 australia@klsmartin.com

Martin Italia S.r.l. Milan · Italy Tel. +39 039 605 67 31 italia@klsmartin.com

Martin Nederland/Marned B.V. Huizen · The Netherlands Tel. +31 35 523 45 38 nederland@klsmartin.com

KLS Martin UK Ltd. Reading · United Kingdom Tel. +44 1189 000 570 uk@klsmartin.com KLS Martin do Brasil Ltda. São Paulo · Brazil Tel. +55 11 3554 2299 brazil@klsmartin.com

Nippon Martin K.K. Tokyo · Japan Tel. +81 3 3814 1431 nippon@klsmartin.com

Gebrüder Martin GmbH & Co. KG Moscow · Russia Tel. +7 499 792-76-19 russia@klsmartin.com

KLS Martin LP

Jacksonville · Florida, USA Tel. +1 904 641 77 46 usa@klsmartin.com KLS Martin Medical (Shanghai) International Trading Co. Ltd.

Shanghai · China Tel. +86 21 5820 6251 china@klsmartin.com

KLS Martin SE Asia Sdn. Bhd. Penang · Malaysia Tel. +604 505 7838 malaysia@klsmartin.com

KLS Martin Taiwan Ltd. Taipei · Taiwan Tel. +886 2 2325 3169 taiwan@klsmartin.com

KLS Martin India Pvt Ltd. Chennai · India Tel. +91 44 66 442 300 india@klsmartin.com

KLS Martin de México S.A. de C.V. Mexico City · Mexico Tel. +52 55 7572 0944 mexico@klsmartin.com

Gebrüder Martin GmbH & Co. KG Dubai · United Arab Emirates Tel. +971 4 454 16 55 middleeast@klsmartin.com

Gebrüder Martin GmbH & Co. KG A company of the KLS Martin Group KLS Martin Platz 1 · 78532 Tuttlingen · Germany P.O. Box 60 · 78501 Tuttlingen · Germany Tel. +49 7461 706-0 · Fax +49 7461 706-193 info@klsmartin.com · www.klsmartin.com